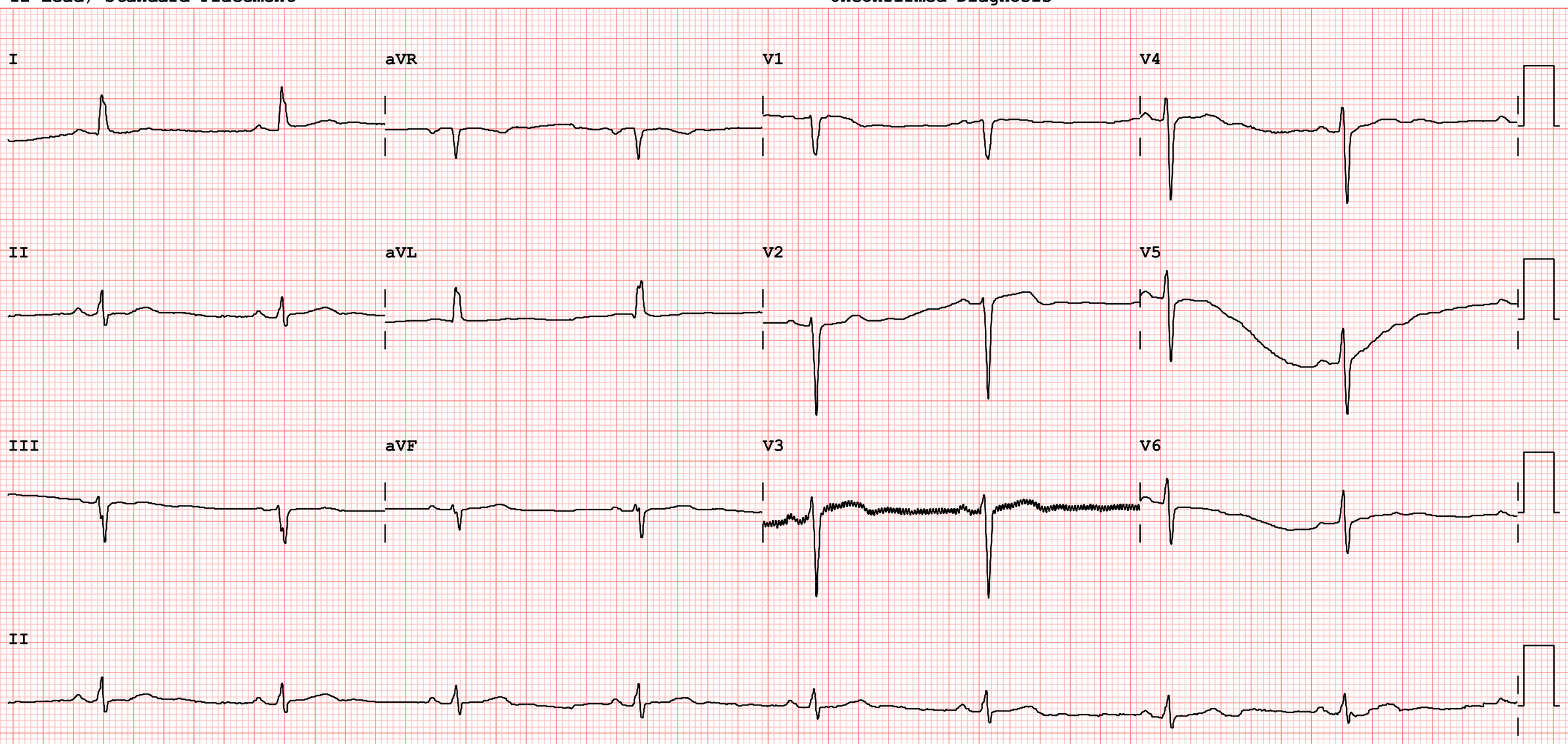
NELLUTLA SAMBAIAH 01/06/2022 12:03:03

60 Years Male SRINIVASA HEART CENTRE,HNK,WGL.

Rate	51	. SINUS RHYTHM	normal P axis, V-rate 50- 99
RR	1176	. BORDERLINE LEFT AXIS DEVIATION	QRS axis (-15,-29)
PR	161	. ABNORMAL R-WAVE PROGRESSION, LATE TRANSITION	QRS area<0 in V5/V6
QRSD	93	. BORDERLINE T WAVE ABNORMALITIES	T/QRS ratio < 1/20 or flat T
QT	424		
QTcB	391		
QTcF	402		
--AXIS--			
P	33		
QRS	-17		
T	43		

- BORDERLINE ECG -

12 Lead; Standard Placement Unconfirmed Diagnosis



Device: Speed: 25 mm/sec Limb: 10 mm/mV Chest: 10.0 mm/mV F 60~ 0.15-150 Hz 100B CL P?